EKG 2

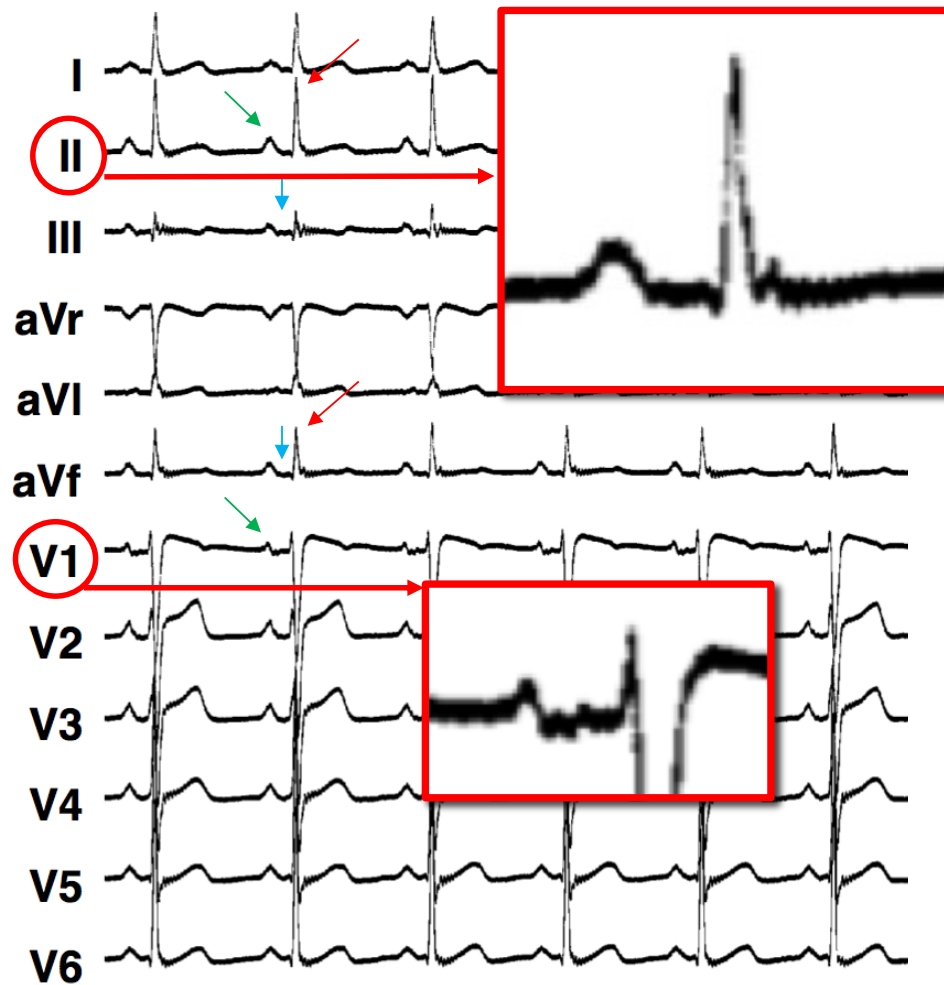

Sinusrhythmus



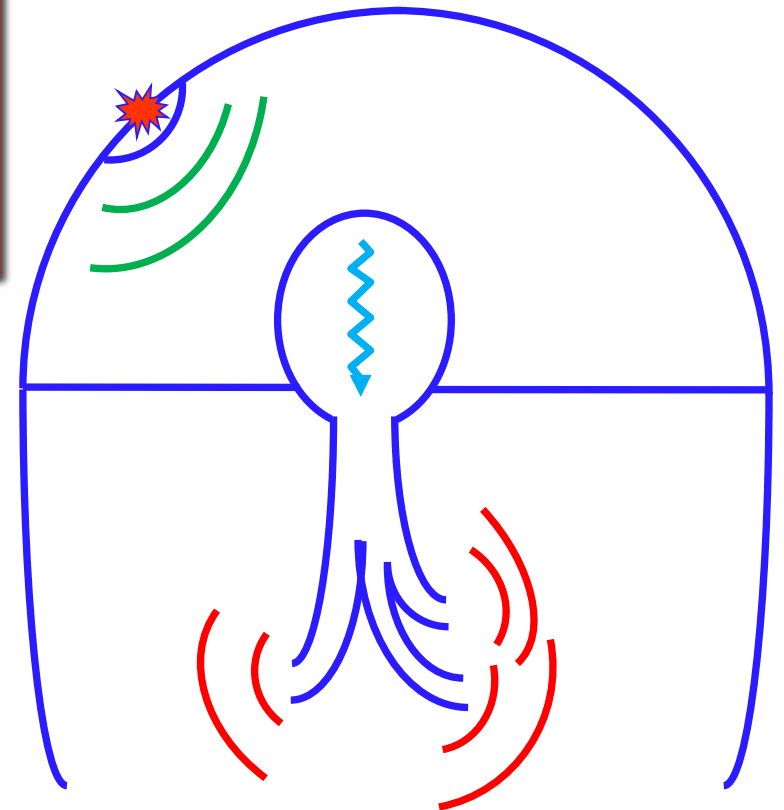

EKG 3





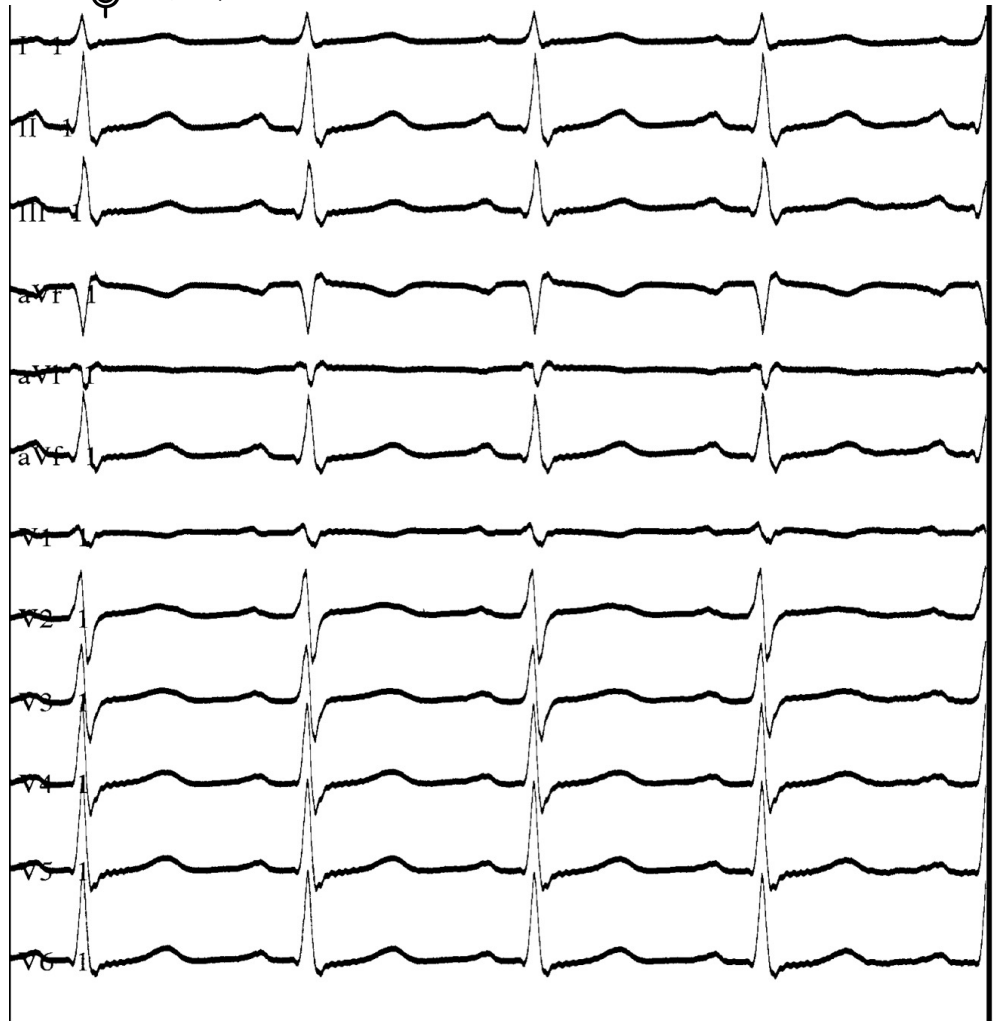

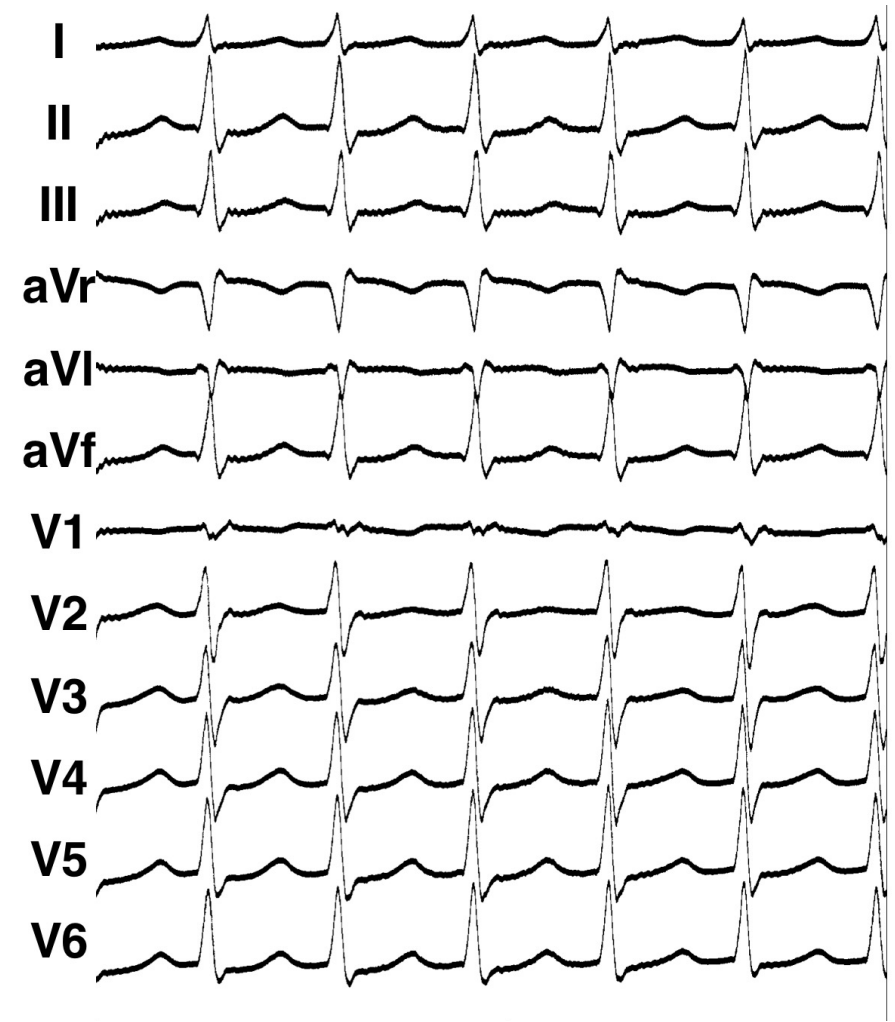

EKG 4





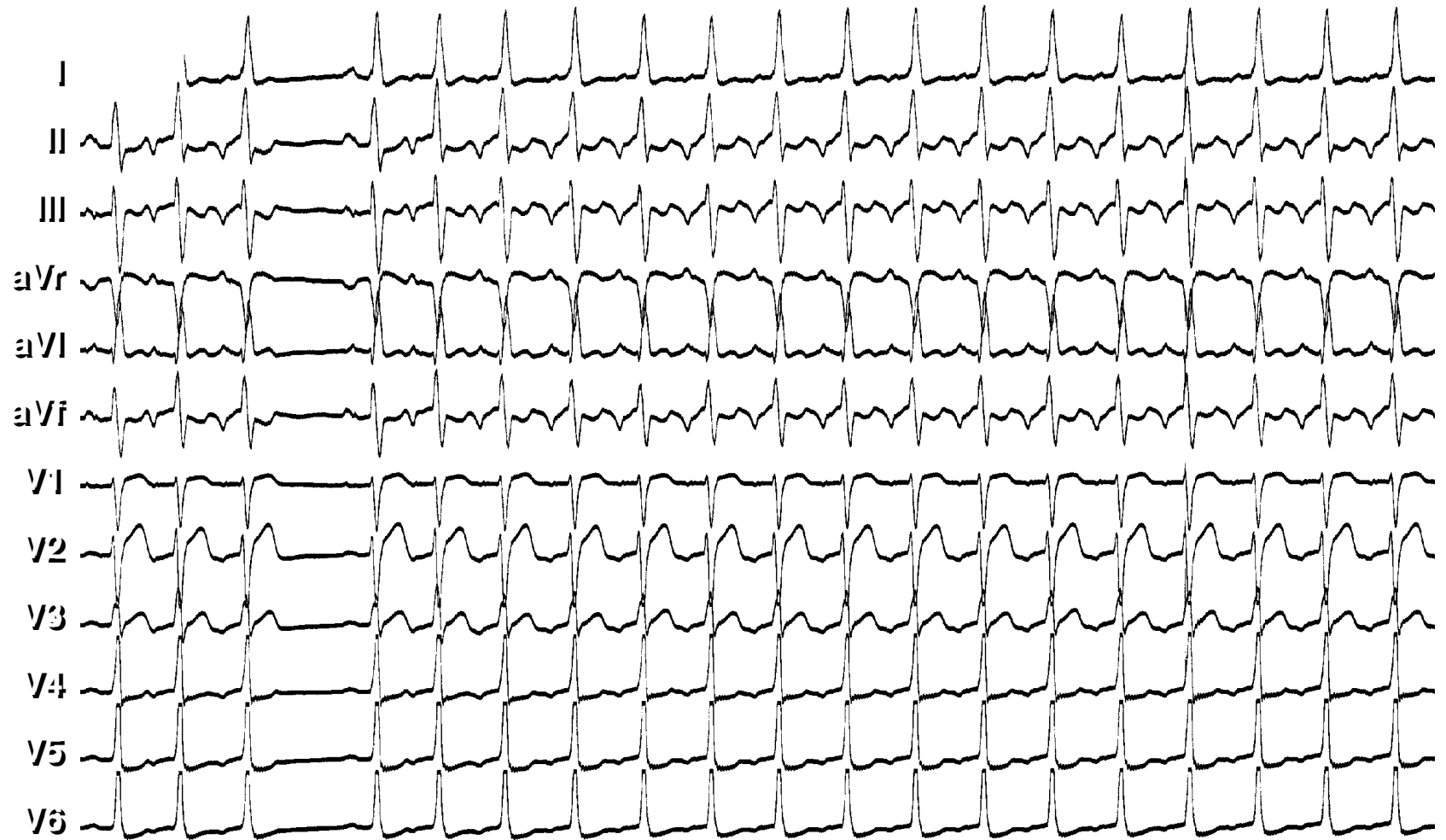

EKG 5

f, 14,5 yol, normal cardiac anatomy, slightly reduced LV-fx, asymptomatic



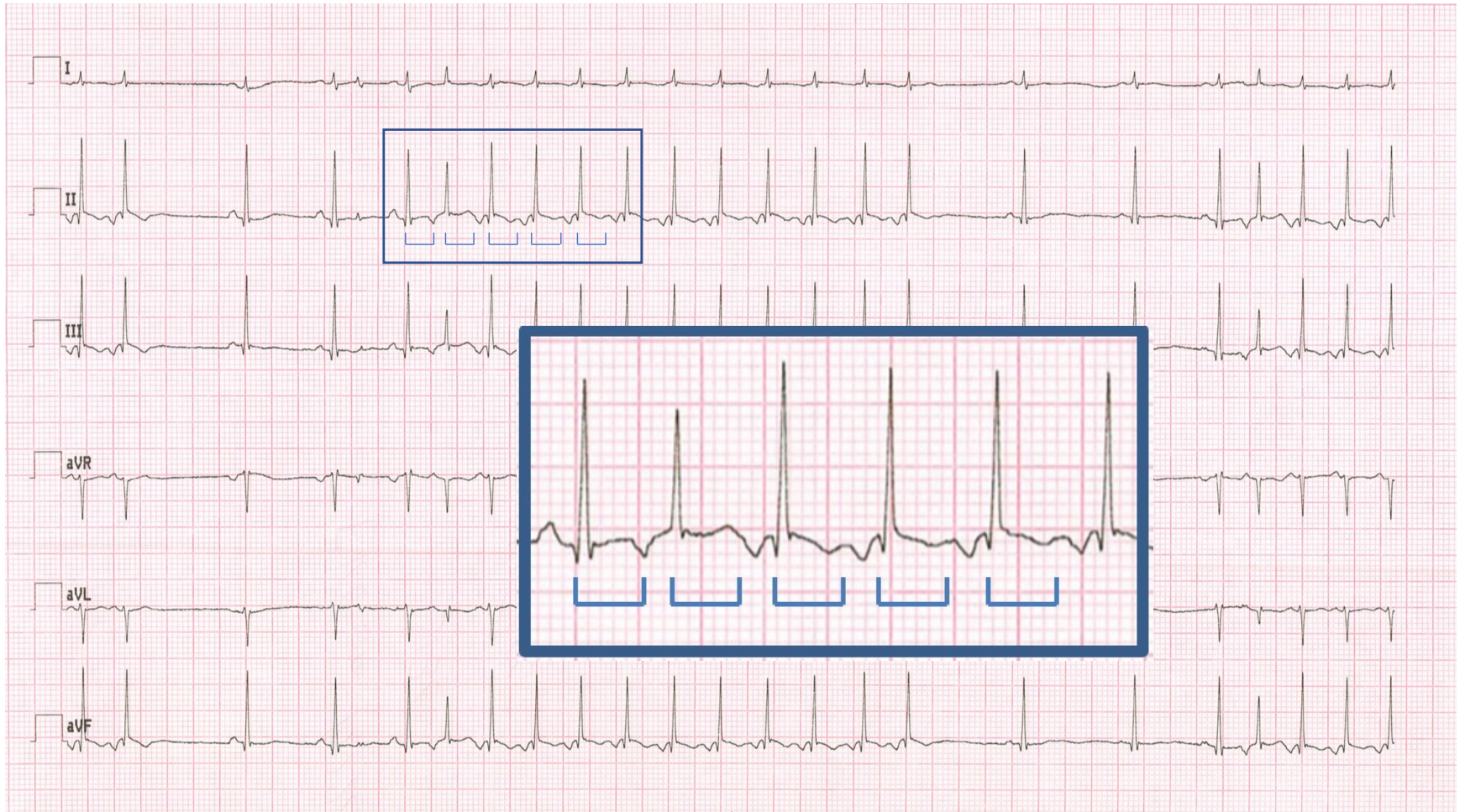

EKG 6

Präexzitation / WPW-Syndrom



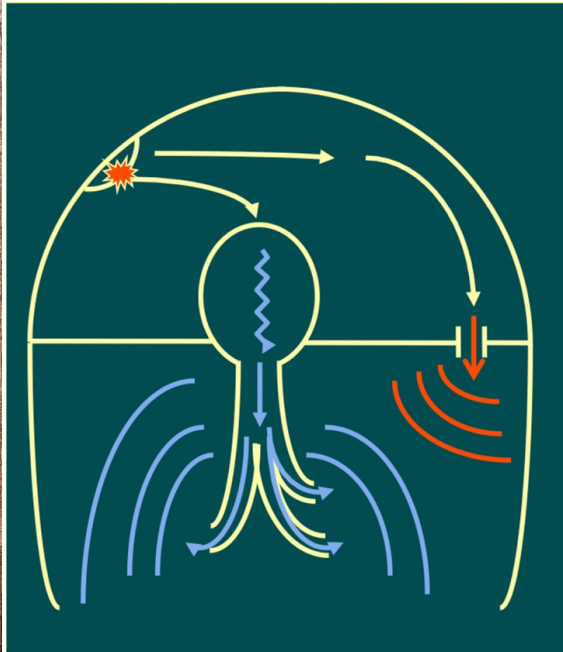

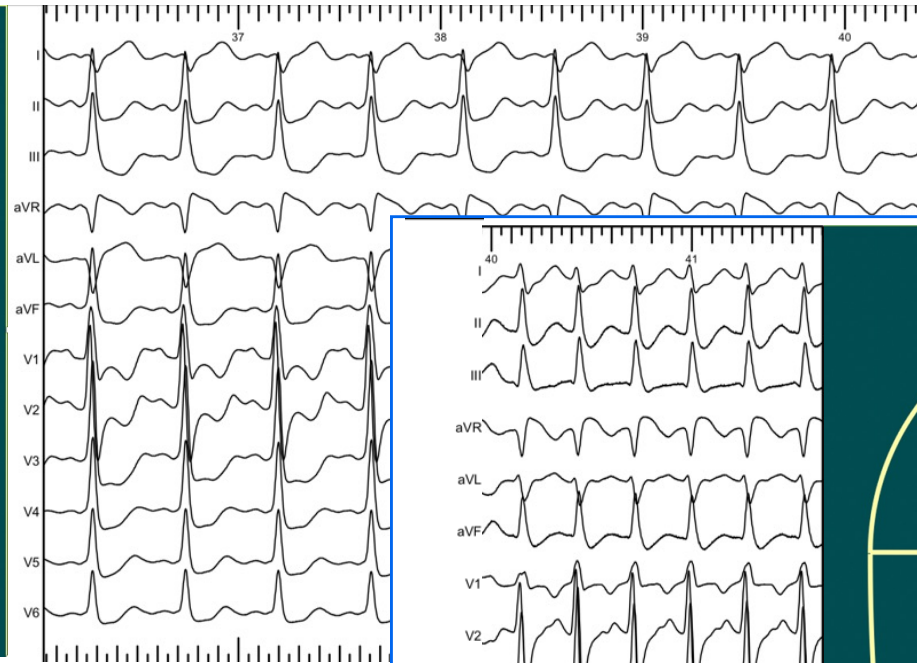

SR



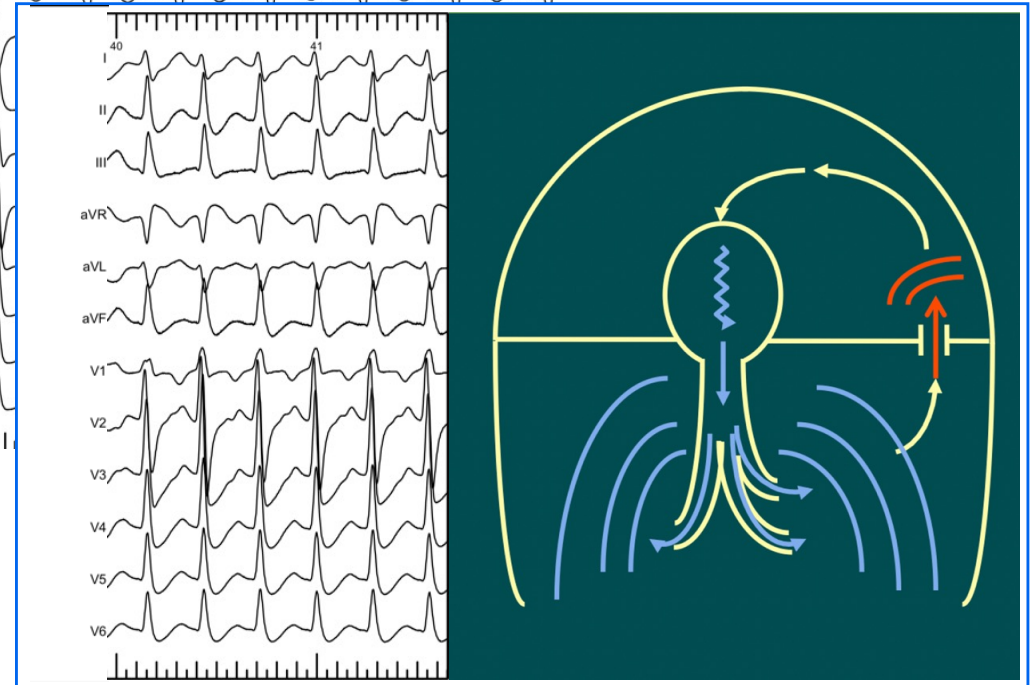

orthodrome
AVRT

